Indian J.L.Sci. 4 (1): 101-104, 2014 ISSN: 2277-1743 (Print) ISSN: 2278-7879 (Online)

VANISHING TUMOUR- A CASE REPORT

A. KUMAR^a, A. K. GUPTA^b, ADITYA KUAMR GUATAM^{c1}, SOMNATH BHATTACHARYA^d AND MOHD. HAROON KHAN^c

abed Department of Pulmonary Medicine UP Rural Institute of Medical Science & Reaseach Saifai Etawah, Uttar Pradesh, India Department of Community Medicine, SHKM Govt Medical College Nalhar (Mewat), Haryana .India

ABSTRACT

Due to the various side effects and resistance of microorganisms towards available antibiotics, new effective drugs are formulated. In this experiment, seeds of Phoenix Dactylifera (Safawy dates) were washed, dried, powdered and extracted using a soxhlet extractor in three solvents and diluted in DMSO. Microorganisms (6 gram negative and 4 gram positive) were cultured and tested for their antimicrobial activity using agar well diffusion method on Mueller Hinton Agar. The zone of inhibition was measured in mm after incubation for 24hrs at 370C. B.subtilis and C.diphtheriae were most sensitive while S.pyogenes and P.aeruginosa were most resistant. MIC-MBC values were 2.5 and 1.25mg/ml respectively. Salmonella paratyphi A and S.dysentriae showed synergism with honey while S.aureus and Salmonella paratyphi B showed antagonism. Synergism was seen with C.diphtheriae for Gentamicin, S.pyogenes for Chloramphenicol, Salmonella paratyphi A and S.dysentriae for Rifampicin while antagonism with S.dysentriae for Chloramphenicol. Phytochemical screening revealed the presence of carbohydrates, proteins, amino acids, flavonoids, phenols, glycosides and phytosterols in the sample.

Localized interlobar(oblique or minor fissure) effusions are relatively rare. But itsimportant to merit recognition. When a patient in congestive failure presents a pulmonary mass like opacity, the possibility of interlobar effusion must be considered. The term "Phantom Lung Tumor" is applied to a transudative interlabor fluid collection in congestive heart failure, which disappears spontaneously with compensation and may reappear with each bout of cardiac decompensation. The localization is believed to be due to pleural adhesions but still pathogenesis is not yetclear (Bernard H. Feder, Stefan P. Wilk).

Case Report

A 75yr old nondiabetic hypertensive exsmokermale presenting to the emergency with chief complains of low grade intermittent fever for 10 days, cough with mucoid frothy sputum for 2days with progressive breathlessness for 10days and BL pedal and facial puffiness for 10days. On examination he had moderate pallor with pitting BL pedal oedema, engorged neck veins, facial puffiness, SpO2 88% room air and BP 150/90. Chest examination revealed Vesicular breath sound with BL basal fine crepitations. Cardiac auscultation had tachycardia and no murmur. ECG showed sinus tachyarrhythmia. Chest X-ray showed right interlobar well delineated shadow not infrequently resembling pulmonary tumour with congested lungs. On clinical suspicion he was

treated with frusemide, ACE inhibitors, digoxin and antibiotics. Post treatment (after 5 days) symptoms & signs improved and chest X-ray showing disappearance of the tumour displayed here.

DISCUSSION

Vanishing tumour or Phantom tumour in congestive heart failure is uncommon but a well-known entity[C. E. Millard 1971]. Due to the small number ofreported cases, the incidence is difficult to estimate. In 1928, Stewart was the first one to report this entity as "interlobarhydrothorax" [. E. Bedfordand J. L. Lovibond 1941]. Phantom tumors predominantly occur inmen in the right hemithorax, with three-quarters of thereported cases in the right transverse fissure and lessfrequently in the oblique fissure. Simultaneous occurrencesin both fissures were reported in about one-fifthof cases while in the left hemithorax were described onlysporadically [K. P. Buch and R. S. Morehead 2000].

Pathogenesis, as per mostly supported hypothesis - adhesions and obliteration of the pleural space around the edge of the fissure is due to pleuritis. Phantom tumors arise whenever the transudation fromthe pulmonary vascular space exceeds resorptive ability of the pleural lymphatics. However, this atypical intrafissural distribution of pleural effusions can also be explained by local increase in elastic recoil by adjacent, partially atelectatic lung that yields a

¹Corresponding author

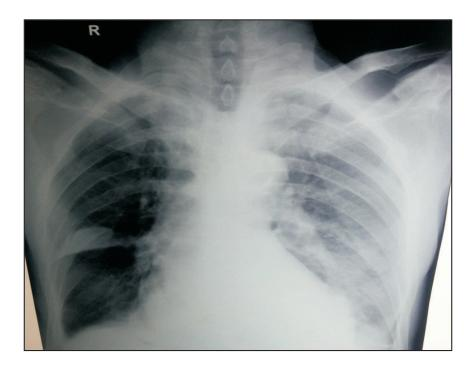

Figure A: Chest X-ray at the Time of Presentation in the Emergency Showing a Well Delineated Shadow in the Minor /Horizontal Fissure with Congested Lung Parenchyma.

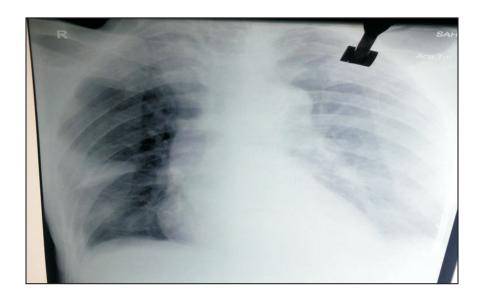

Figure B: Chest X-ray After 3 Days of Treatment With Diuresis, Antihypertensives, Digitalisation and Antibiotics.

102 Indian J.L.Sci. 4 (1): 101-104, 2014

KUMAR ET AL.: VANISHING TUMOUR- A CASE REPORT

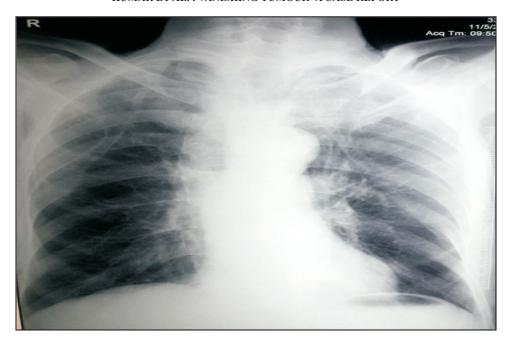

Figure C: Chest X-ray After 5 Day of Treatment Showing Disappearance of Shadow-Vanishing Tumour

"suction cup" effect and favorsloculation of liquid even in the absence of pleural adhesions [P.Stark and A. Leung 1996]. The right-sided predilection of phantom tumor is best explained by the greater hydrostatic pressure existing on this side in comparison with left in congestive heart failure which results in impaired venous and lymphatic drainage causing loculation of fluid [J. G. Rabinowitzetal 1978]. Differential diagnosis of loculated pleural effusions within the fissure includes -

- A. Transudates left ventricular failure or renal failure,
- B. Exudates parapneumonic pleural effusions, malignant pleural

effusions, and benign asbestos-related pleural effusions, hemothorax, chylothorax, and fibrous tumors originating from the visceral pleura of the interlobar fissure [B. M. Haus et al 2003].

In our case patient developed lower respiratory tract infection which precipitated the event of congestive cardiac failure in this hypertensive patient. Hence he responded well to antibiotics and diuresis antihypertensives and digitalisation. Symptoms improved and radiological shadows cleared with subsequent days to follow (3 to 5 days).

REFERENCES

Bernard H. Feder, StefanP. Wilk .Localized Interlobar Effusion in Heart Failure: Phantom Lung Tumor.

- W. I. Gefter, K. R. Boucot, and E. W. Marshall, "Localized interlobar effusion in congestive heart failure; vanishing tumor of the lung," Circulation, 1950; 2(3):336-343.
- C. E. Millard, "Vanishing of phantom tumor of the lung localized interlobar effusion in congestive heart failure," Chest 197I; 59(6):675-677.
- D. E. Bedfordand J. L. Lovibond, "Hydrothorax inheart failure," British Heart Journal. 1941; 3(2): 93-111.
- K. P. Buch and R. S. Morehead, "Multiple left-sided vanishingtumors," Chest 2000: 118(5):1486-1489.

Indian J.L.Sci. 4 (1): 101-104, 2014

KUMAR ET AL.: VANISHING TUMOUR- A CASE REPORT

- P.Stark and A. Leung, Effects of lobar atelectasis on the distribution of pleural effusion and pneumothorax. Journal of Thoracic Imaging 1996;11(2), 145-149.
- J. G. Rabinowitz and T. Kongtawng, Loculated interlobarair fluid collection in congestive heart failure, Chest 1978; 74(6): 681-683.
- B. M. Haus, P. Stark, S. L. Shofer, and W.G.Kuschner, Massive Pulmonary pseudotumor, Ches 2003;124 (2): 758-760.

104 Indian J.L.Sci. 4 (1): 101-104, 2014